

THE NEXT GENERATION IN WOUND DRESSINGS



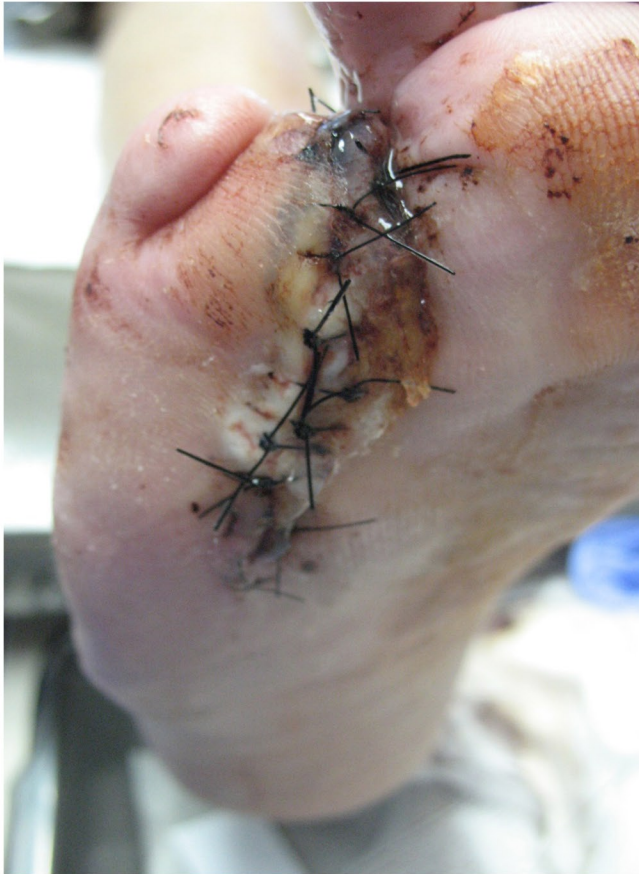

Day 3



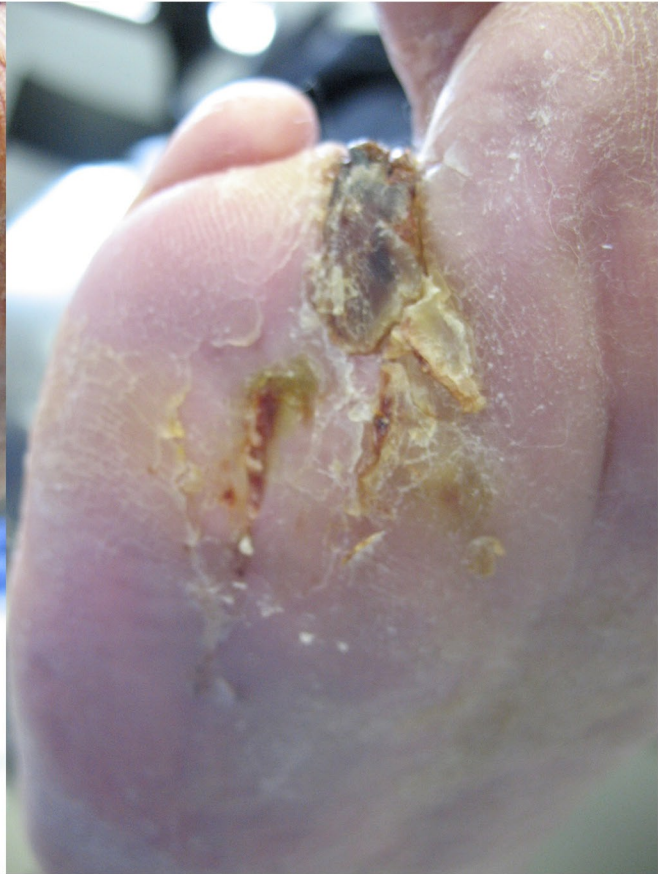

Day 21

Patient Summary

72-year-old male diabetic patient underwent non-elective surgical resection of his 4th metatarsal head secondary to acute osteomyelitis. Wound was closed on day 3 post-operatively with use of SilvrSTAT[®]. Wound coapted and healed.

PMH: NIDDM; HTN; hyperlipidemia; neuropathy; previous partial 3rd ray amputation

Clinical Course

SilvrSTAT[®] was applied post-operatively every 3rd day with non-adhesive contact layer dressing.

EL-3