

# THE NEXT GENERATION IN WOUND DRESSINGS



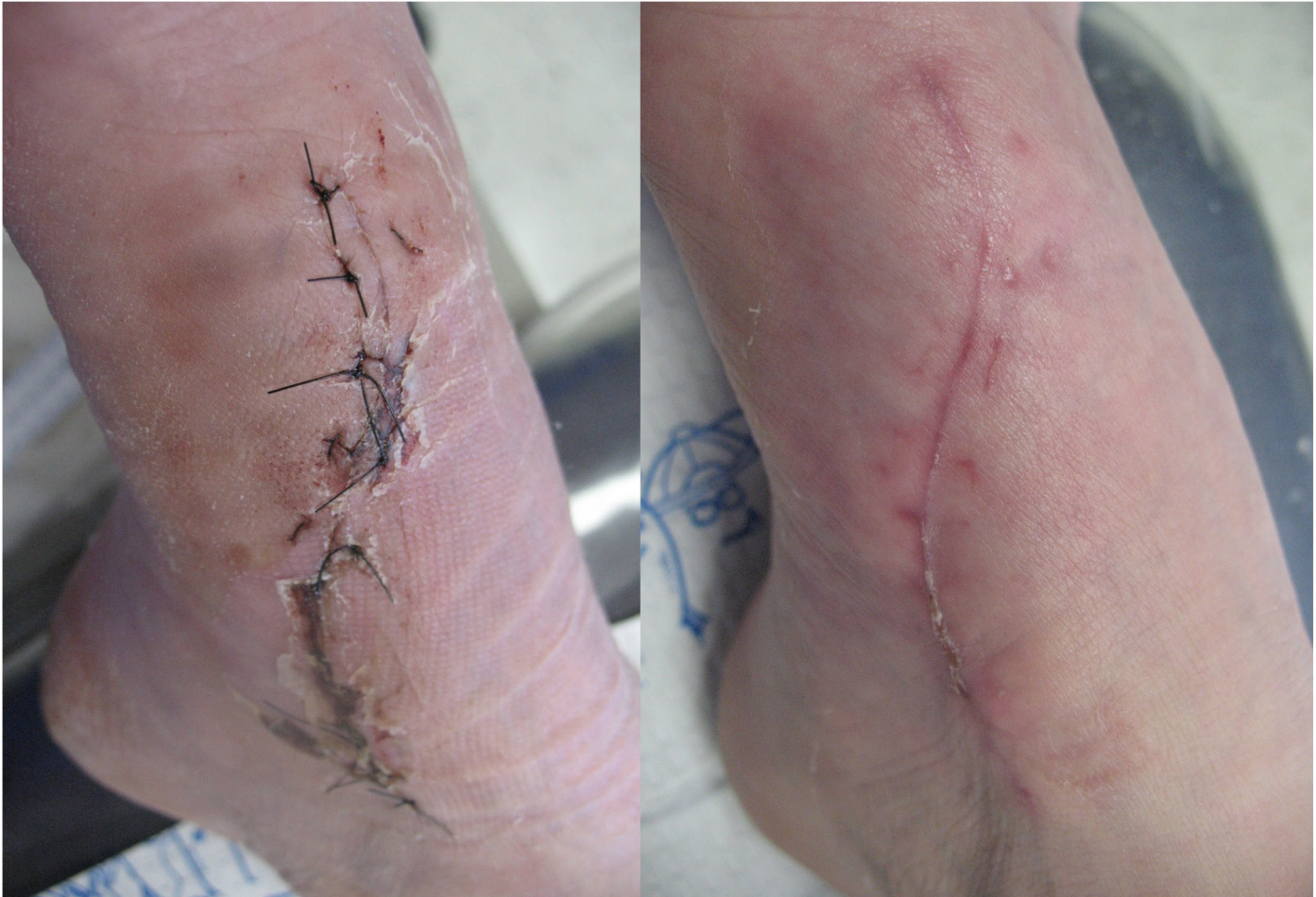

**Day 7**

**Day 21**

## **Patient Summary**

34-year-old female underwent emergency incision and drainage of abscess to her right foot secondary to IV Dilaudid injection abuse. Wound closed post I&D at day 4, with application of SilvrSTAT<sup>®</sup>.

**PMH:** Drug abuse (+); hepatitis C

## **Clinical Course**

SilvrSTAT<sup>®</sup> was applied weekly for 2.5 weeks until coaption of tissues. Sutures removed at day 21 without signs of infection, dehiscence or pullout.

**EL-4**